

Angell Hospital

München Showroom

WR-3D Mess-Report

Name Jeschioro Martina
ID 0004026
Geschlecht Female
Alter 63Y
Körperteil Full Spine
Anlage ANGELL WR-3D System
Datum Studie 2025/10/20

MPR Darstellung



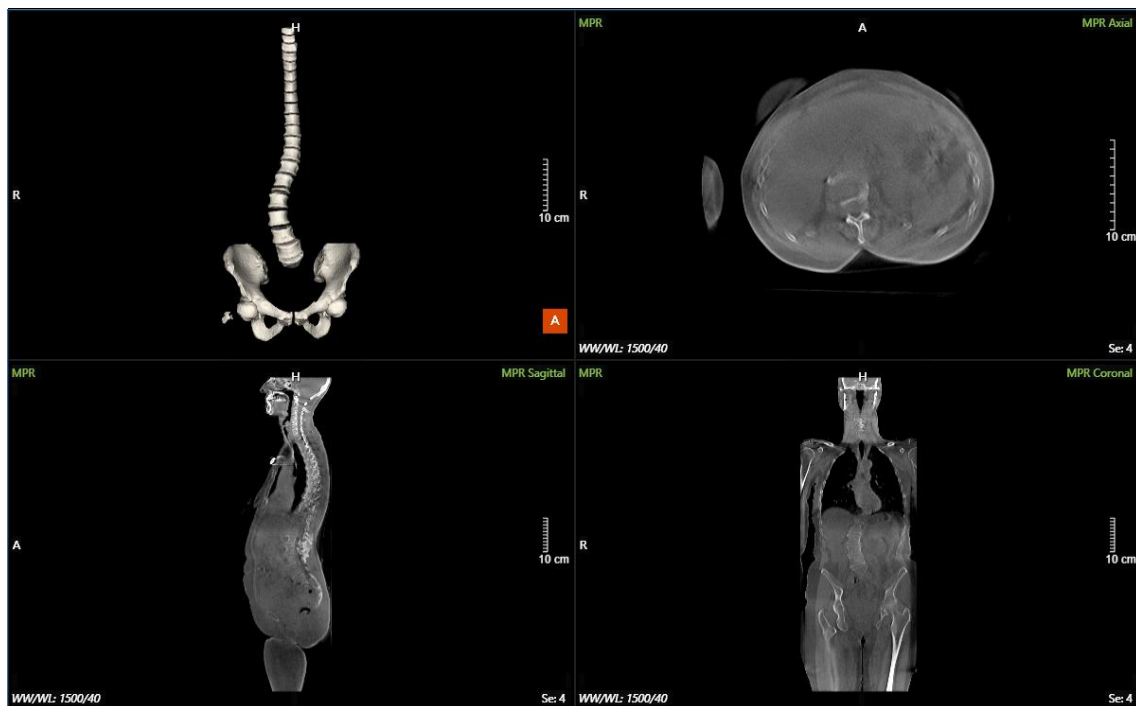

Skelett Darstellung



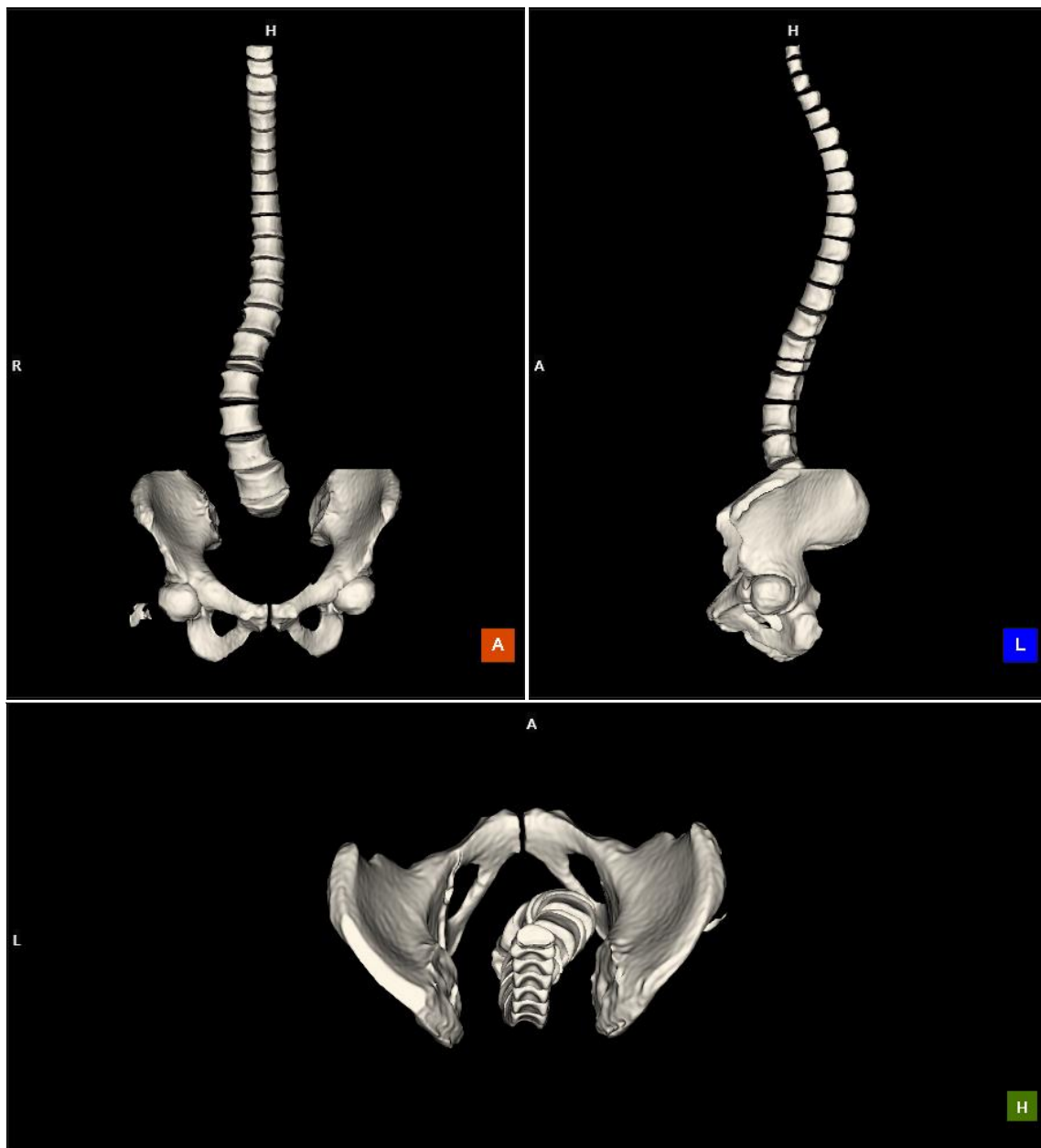

Skelett Darstellung



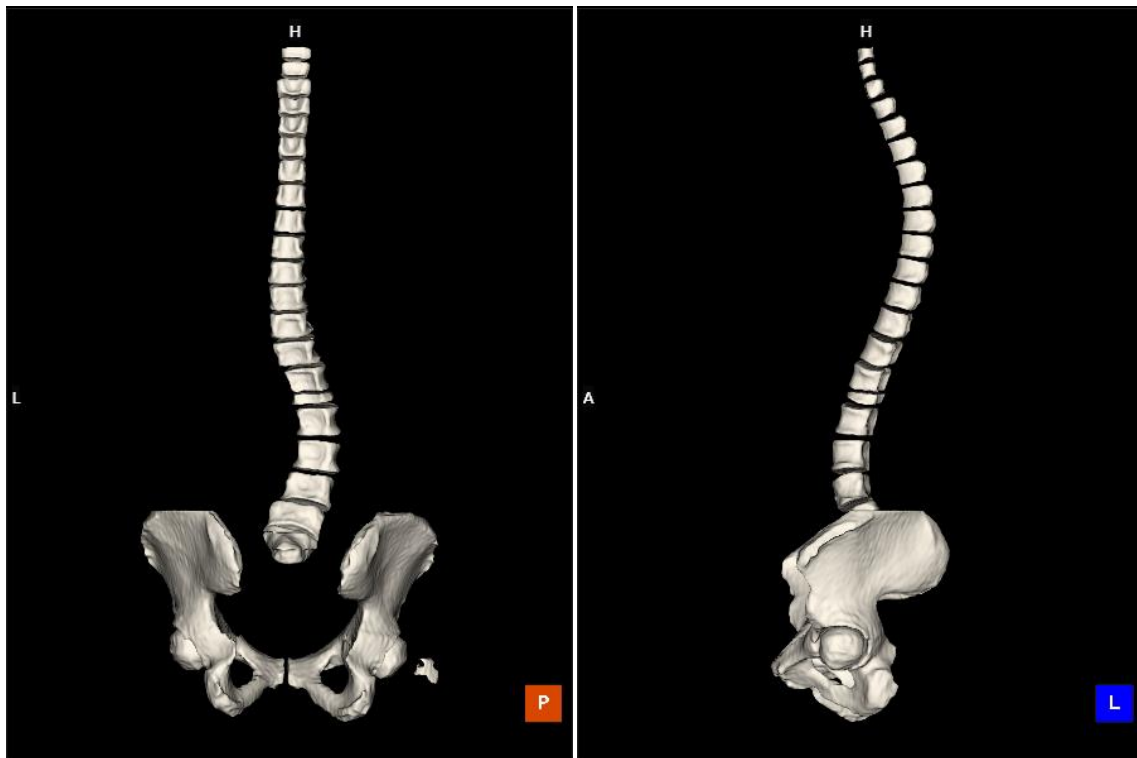

Full Spine Parameters (Scoliosis Parameters)

Name		Value	Image
Maximum Left Scoliosis (T5-T8-T11)	Cobb Angle	13.8° (Left)	
	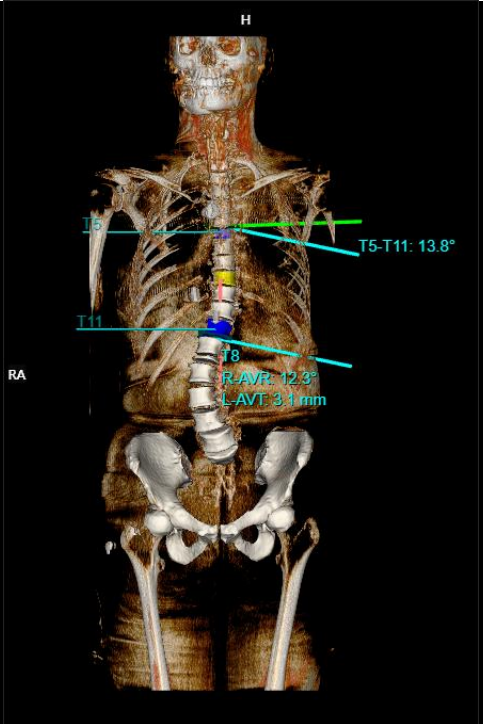 Start Vertebrae	T5	
	Apical Vertebrae (Rotation and Translation)	T8, 12.3° (Right), 3.1 mm (Right)	
	End Vertebrae	T11	
Maximum Right Scoliosis (T11-L2-S1)	Cobb Angle	29.6° (Right)	
	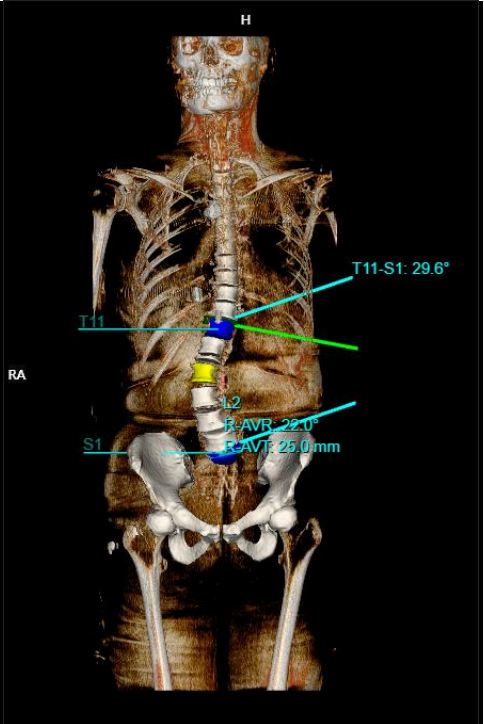 Start Vertebrae	T11	
	Apical Vertebrae (Rotation and Translation)	L2, 22.0° (Right), 25.0 mm (Left)	
	End Vertebrae	S1	

Full Spine Parameters (T1 Parameters)

Name	Value	Image
T1 Tilt (T1T)	0.4° (Right)	
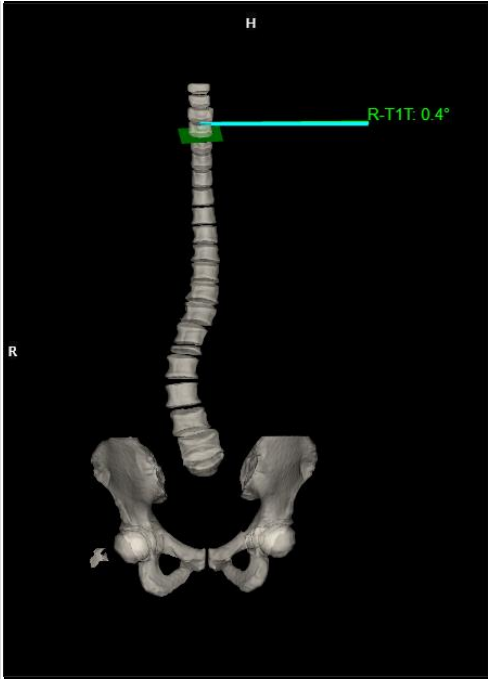

T1 Slope (T1S)	19.5° (Anteversion)	

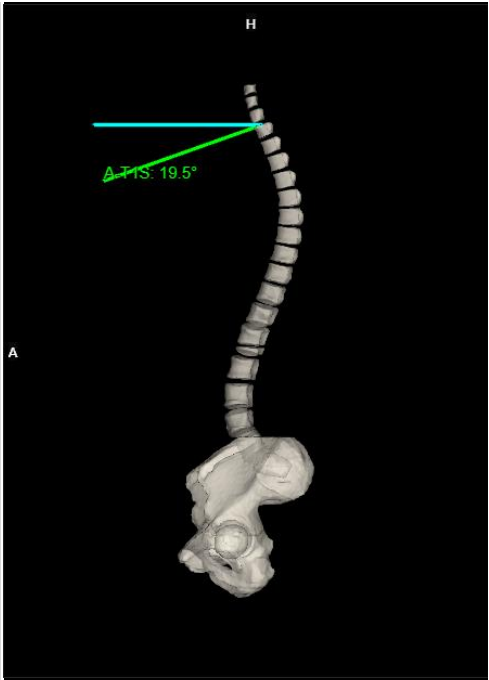

Full Spine Parameters (Spine Balance)

Name	Value	Image
Trunk Shift (TS)	0.0 mm (Right)	
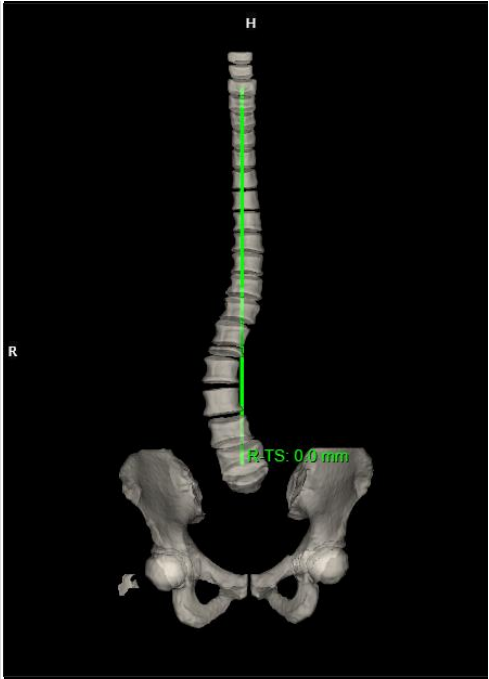

Sagittal Vertical Axis (SVA)	16.0 mm (Anteversion)	

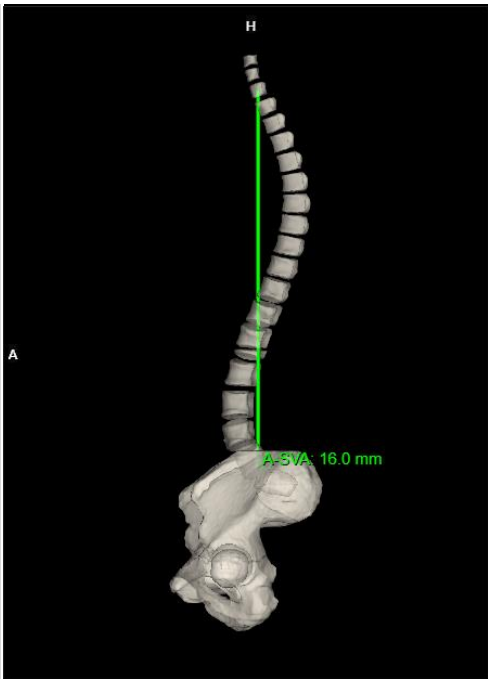

Full Spine Parameters (Spinal Sagittal Balance)

Name	Value	Image
Thoracic Kyphosis (T1-T12)	26.8°	
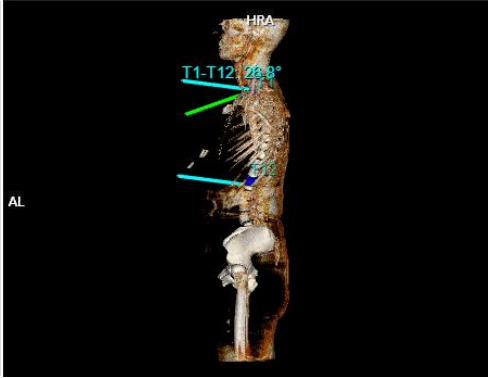

Thoracic Kyphosis (T4-T12)	22.1°	
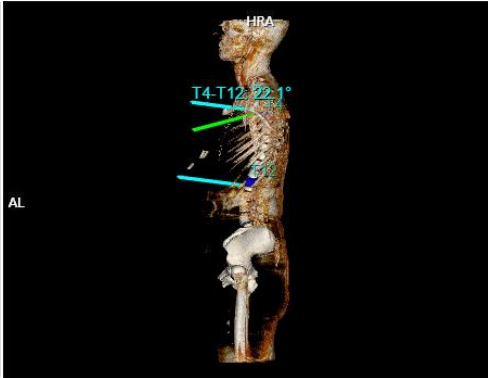

Lumbar Lordosis (L1-L5)	42.8°	
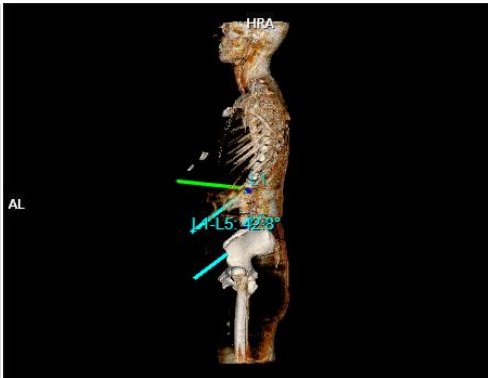

Lumbar Lordosis (L1-S1)	49.1°	

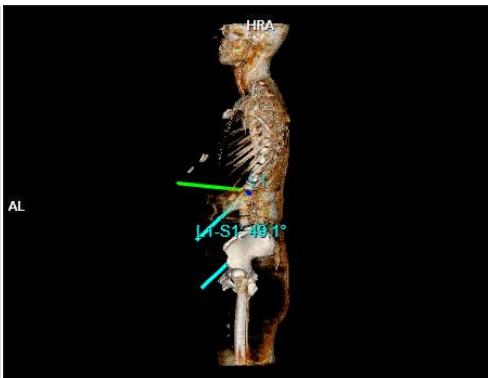

Full Spine Parameters (Vertebral Rotation Parameters)



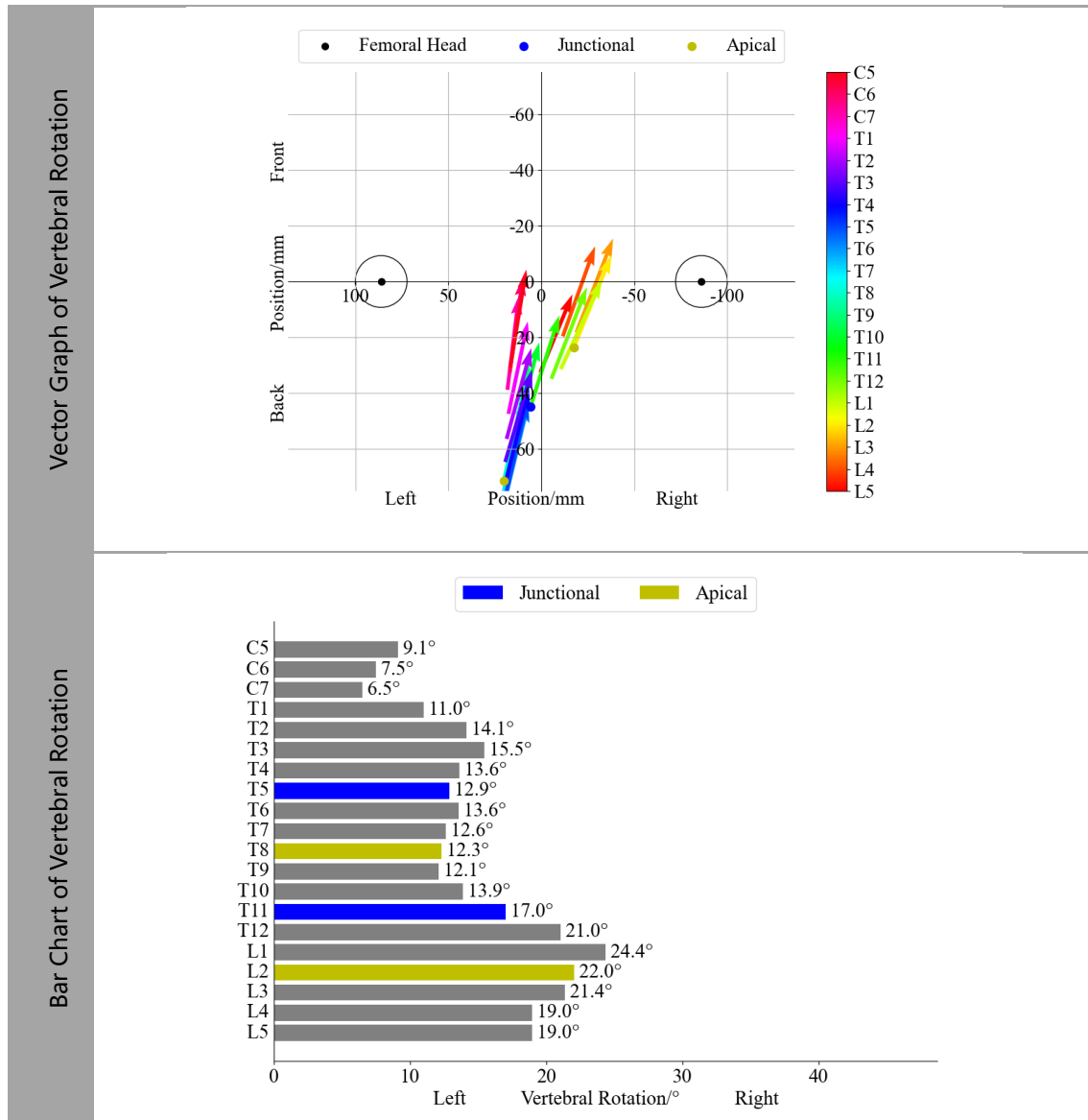

Full Spine Parameters (Pelvic Parameters)

Name	Value	Image
Pelvic Incidence (PI)	67.5°	
Sacral Slope (SS)	43.7°	
Pelvic Tilt (PT)	23.8°	
Coronal Sacral Slope (CSS)	14.6° (Right)	
Pelvic Obliquity (PO)	6.8 mm (Right)	
Axial Pelvic Tilt (APT)	4.9° (CCW)	